### Haematological, Biochemical and Immunomorphologic Changes in dogs with Melanoma and Melanocytoma

Nurgul Sarsenbekovna Montayeva, Kaisar Zhalitovich Kushaliyev, Malik Shalmenov, Makhambet Ginayatovich Gusmanov and Marat Myrzabekovich Sadenov

West-Kazakhstan Agrarian-Technical University Named After Zhangir Khan, The Republic of Kazakhstan, 090009, Uralsk, Zhangir Khan Street, 51, Russia.

DOI: http://dx.doi.org/10.13005/bbra/1668

(Received: 10 January 2015; accepted: 10 February 2015)

The purpose of this study is to analyze the disease incidence in dogs with melanoma and melanocytoma living in the territory of Uralsk. Dogs with neoplastic diseases of the skin were objects of research. Predominant localization of tumors in dogs, were observed in the mouth cavity. Mostly male dogs aged 9 to 12 years came down with melanoma and melanocytoma. Among the diseased purebred dogs the golden retrievers were encountered most of all.

**Key words:** Melanoma, tumor, melanocytoma, dogs.

Melanoma is a malignant tumor that develops from melanocytes - pigment cells that produce melanin. Usually it is a dark spot or new formation of a round shape with irregular edges. It is characterized by dark color, glossy surface and a tendency to Degradation(MacEwen E.G. *et al*, 1999).

As reported by (BarkerB. F. et al, 1997), (Ramos-VaraJ.A. et al, 2000), (Rapidis A.D. et al, 2003), (Eisen D., VoorheesJ. J., 1991), (Umeda M. et al, 2002), (Pour H., 2008), (TanakaN. et al, 2004), (PatrickR. J., FenskeN. A., MessinaJ. L., 2007), (EbenezerJ. et al, 2006), (SanchezJ. et al, 2007) melanoma in dogs is typically localized intunica mucosa of mouth.

According to (Vinores S. A. *et al*, 1995), (Singh A. D., Bergman L., Seregard S., 2005) melanoma isless localized on the eye retina.

As noted by (Withrow S.J., David M. Vail, 2007) the etiology of melanocytic tumors in animals is insufficiently studied. Since melanoma occurs mainly on the skin coated with hair or in the mouth cavity, many authors assert that solar radiation is not the leading element in the development of tumors in dogs, whereas in humans, ultraviolet irradiation is one of the main predisposing factors. Melanoma is most often encountered in males, comprising from 2 to 9% of all malignant neoplasms. As a rule, it occurs in dogs older than 10 years. Skin melanoma is more common in dogs of small breeds, especially in Cocker Spaniels, poodles, scottish terriers, cockers, dachshunds and the dogs of other breeds with a strong pigmentation of the tunica mucosa of mouth and skin covering. Some discrepancy in the data for pedigree predisposition of dogs to the emergence of melanoma can be relative to the pronouncement of the population of

 $<sup>^{\</sup>ast}$  To whom all correspondence should be addressed.

a particular breed in a country where the study was conducted (Mitin V.N., Kozlovsky N.G., 2005). As noted by (Folkman J., Cole P., Zimmerman S., 1966), (Williams L. E., Packer R. A., 2003), (Dewhirst M. W. et al, 1985), (Hyman J. A., Koch S. A., Wilcock B. P.,2002), (Minami T., Patnaik A. K., 1992)melanoma is characterized by violent and early metastasis. The two main ways metastasing are lymphatic and hematogenous. Regional lymph nodes, less distant ones are affected most often. There are often metastases in the skin. They have the form of multiple small, rashes of brown or black color slightly raised above the skin. Hematogenous metastases may occur in any organ, but usually he lungs, liver, brain and adrenals are affected.

### **METHODS**

Diagnosis of melanoma in dogs was conducted on the basis of physical examination of animals, hematological, cytological and histological studies.

For cytological examination smears obtained by applying the glass slide to ulcerated tumor surface were taken, then the surplus fluid were removed using a paper towel. The smears were colored by the Leishman's method.

For histological examinations the material were obtained by incisional and excisional biopsy. The obtained material was fixed in 10% neutral formalin aqueous solution. To obtain histological sections paraffinembedding is used. The method of coloring sections with hematoxylin and eosin was used. Microscopic examination was carried out using a microscope of NikonEclipseE100 brand.

Haematological and biochemical examinations of blood of ill animals subject to finish treatmentwere carried out using aAbacusjunior hematology analyzer and Stat-Fax-1904 biochemical analyzer, for the following parameters: number of erythrocytes, leukocytes, platelets, lymphocytes, hemoglobin, erythrocyte sedimentation rate, total protein, glucose, cholesterol, creatinine, total bilirubin.

It was established that by differential counting of leukocytes and lymphocytes in neoplasms of the skin in dogs the arithmetical average data exceed compared to the norm.

### RESULTS AND DISCUSSION

### Haematological examination of blood

We examined 78 dogs with suspected tumors of the skin in the "Talap" veterinary clinics from September 2013 to December 2014.

Skin melanoma was found in 16 of 78 dogs(20.5% of total number examined dogs) and melanocytomain 8 dogs (10.2% of the total number of the examined dogs). 24 dogs were subjected to complete examination, including hematological, cytological and histological study.

As a result of hematological examinations of the dogs blood deviations were detected in all respects compared with the norm.

**Table 1.** Occurrence of melanoma and melanocytoma in dogs

Localization	Number				
of a tumor	Total	Malignant	Benignant		
Mouth cavity	15	10	5		
Lips	7	5	2		
Eyes Total number of	2	1	1		
dogs with tumors	24	16	8		

**Table 2.** Determination of melanoma and melanocytoma incidence in dogs depending on age

Localization of a tumo	r	Number	
and age of an animal	Total	Malignant	Benignant
0-3 years old	3	3	0
3-6 years old	1	1	0
6-9 years old	5	2	3
9-12 years old	8	4	4
12 years old and over Total number of dogs	7	6	1
with tumors	24	16	8

<sup>0-3</sup> years old - 3 cases (12.5% of all dogs with spontaneous tumors), 3 of them are malignant (100% of cases in this age group), 0 - benignant (0%);

<sup>3-6</sup> years old - 1 case (4%), 1 of them is malignant (100%) 0 - benignant (0%);

<sup>6-9</sup> years old - 5 cases (20%), 2 of them are malignant (40%), 3 - benignant (60%);

<sup>9-12</sup> years old - 8 cases (33.3%), 4 of them are malignant (50%), 4 - benignant (50%);

<sup>12</sup> years old and over - 7 cases (29%), 6 of them are malignant (85%) 1 - benignant (14.3%).

Breed	Melanoma		Melanocytoma	
	Number	%	Number	%
Golden Retriever	4	25	0	0
Half-breed	4	25	4	50
Poodle	2	12.5	0	0
Labrador	2	12.5	0	0
Tibetan Terrier	1	6.25	0	0
Pekinese	1	6.25	0	0
Bernese Mountain Dog	1	6.25	0	
Rottweiler	1	6.25	1	12.5
Briard	0	0	1	12.5
Soft-coated Irish Terrier	0	0	1	12.5
Fox terrier	0	0	1	12.5
Total	16	100	8	100

**Table 3.** Distribution of the incidence of melanoma and melanocytoma in dogs depending on the breed

In the study of hemoglobin in the blood of animals of the examined groups its decline by 18%, respectively with P < 0.05 was noted.

Besides that the decrease of the number of erythrocytes by 9.3% was also noted. Our examinations show that the reduction of these indicators is clinically significant and corresponds to a low level of acceptance probability (P < 0.05).

Normochromic anemia, which arose due

to neoplastic processes occurring in the skin, hemolysis of erythrocytes and hemoglobin synthesis abnormality is observed in the tested animals.

Our assumption confirms the presence of thrombocytopenia in animals, where the number of platelets is decreased by 12.5% compared with the norm.

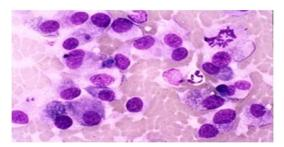

**Fig. 1.** Epithelioid melanoma. Cytogram, Leishman staining.

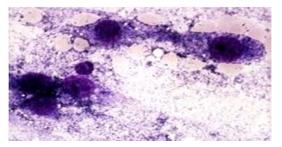

**Fig. 2.** Spindle-shaped cells melanoma. Cytogram, Leishman staining

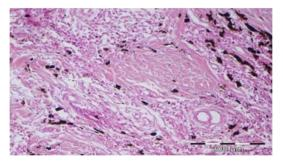

**Fig. 3.** Weakly pigmented melanocytoma: (x 20; staining by hematoxylin-eosin)

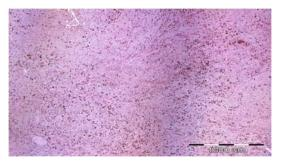

**Fig. 4.** Melanoma of mixed-cell-type (x 100; staining by hematoxylin - eosin)

Erythrocyte sedimentation rate (ESR) for neoplasms on thedogs' skin is higher in comparison with the norm by 19.0%.

The obtained data suggest that the increase in erythrocyte sedimentation rate is one of the valuable indicators for cancer, because it gives an opportunity to make out the differential diagnosis between inflammation process and a neoplasm.

It was established that the differential counting of leukocytes and lymphocytes in neoplasms of the skin in dogs the arithmetical average data exceed compared to the norm.

So the difference in percentage of leukocytes number in dogs was 25.8% with a high level acceptance probability (P <0.001). The increase in digital indicators shows the initial stage of leukocytosis.

In the study of biochemical parameters of ill animals' blood the level of glucose increased by 8.4%, respectively, at a high level of acceptance probability (P < 0.001). At the same time the increase in the amount of total bilirubin by 16.2% was revealed, which indicates abnormality of the energy function and liver pigmental metabolism.

Abnormal liver function is observed in dogs with melanoma, which indicates the increase of the level of cholesterol in the blood serum and this figure was above the normal range of 5.8%.

Despite thechanges inthe biochemical blood picture in ill animals, the amount of total protein remained within the normal range, indicating that the preservation of protein - synthesizing function of the liver.

All registered changes in the morphological and biochemical indicators of blood in ill dogs with melanoma show the development of normochromic anemia, increase of erythrocyte sedimentation rate, hypoglycemia, hyperbilirubinemia, increased amount of cholesterol.

## Results of cytological and histological examinations

The materials of studyof drugs of pathological conditions of the skin are presented below. Every form of tumor is characterized taking into account the data obtained from the microscopic (cytological) study. As it can be seen in the micrograph (Figure 1) tumor cells in smears areof round, incorrectly rounded and ovalform, located

separatelyin form of friable aggregates that bear a resemblance with epithelial cells.

The cell nucleuses are blade, beanshaped, have irregular contours. Nucleus chromatin structure is relatively uniform, finegrained. Cytoplasmof cells is abundant, with smooth contours.

As it can be seen in the micrograph (Figure 2), tumor cells have an elongated spindle-shaped and located separately, by clusters, intertwined by cytoplasm appendages in the form of beams.

The nuclei are round and oval. Cytoplasm is coloredbasophilously, it has appendages of different lengths. Dust-like melanin granules are mostly concentrated in the appendages of the cytoplasm, which gives them a grainy appearance.

The results of histological examinations are presented in the figures 3, 4.

As it can be seen in the photomicrograph (Figure 3), infiltrate of mononuclear cells, some of which contain large amount and some minimal amount of melaninis, is observed in soft tissues. The cells found in humus tissue are extremely edematic, and dilatation of apocrine glands and strong pigmentation of the epidermis is observed in subepidermal tissue.

As it can be seen in the micrograph (Figure 4), hyperplasia of melanocytes is observed in tumor tissue. The cells are well pigmented by melanin. In some cells cell structure cannot be even seen due to pigmentation. Less pigmented cells are mostly round with large round nuclei. The cells borders are not distinguishable. In some spotsthe spindle-shaped cells which in most cases are also pigmented are seen. Strong pleomorphism is pronounced. In some melanocytes cytoplasm granularity can be seen, also dual-core and giant cells are revealed.

# Analysis of data concerning melanoma and benign(ant)incidence

From the data on the incidence of melanoma and benign(ant) 16 of 24 tumors were malignant, 8 - benignant.

Thus, 66.6% of all tumors accounted for malignant neoplasms, and 33.3% - benignant. (Table 1).

The tumors of surface localizations were most accessible for examination during outpatient examination.

Thus, tumors more frequently affect the mouth cavity (62.5), then the lips (29.2%) and the eyes (8.3%) of dogs.

Melanoma and melanocytoma in dogs were diagnosed in different age groups (Table 2).

Thus, in the first place the dogs aged 9 to 12 years develop melanoma and melanocytoma most often. The second place is taken by the age group of from 12 years and older. The average age of the dogs suffering from spontaneous tumors is approximately 9.4 years. At the same time in the most adult age group of dogs (12 years and older) the incidence of malignant tumors is significantly higher than the number of benignant tumors. In other age groups, the number of dogs with malignant and benignant tumors is about the same.

Among the dogs affected by melanoma, the percentage of females was 25% and males 75% (12 males and 4 females).

Among the dogs affected by melanocytoma, the percentage of females was 37.5%, the percentage of males -62% (5 males and 3 females).

Thus, preferably males develop melanoma and melanocytoma.

During outpatient examination we recorded neoplasms in dogs of different breeds, as well as in half-breed and outbred dogs(Table 3).

The relative share of purebred dogs, suffering from melanoma patients and melanocytoma, was 67%, half-breed dogs - 33.3%.

Most often among the diseased purebred dogs there are: Golden Retrievers (25%), poodles and Labradors (12.5%). Less frequently tumor diseases were diagnosed in such breeds as: Tibetan Terrier, Bernese Mountain Dog, Rottweiler, briard, Soft-coated Irish Terrier, Fox Terrier and Pekinese (6.25%).

### CONCLUSIONS

Thus, during examination of the blood of the dogs with skin melanoma there are observed various deviations of hematological parameters of blood and erythrocyte sedimentation rate, glucose, cholesterol, creatinine, and total bilirubin, the emergence of anemia processes, affecting the intensity of natural organism protection. Also it was found that the pathological characteristics of spontaneous melanoma in dogs are very similar to human skin melanoma according to morphological pattern and the clinical course.

We found that among total number of examined dogs, 16 of 24 neoplasms were malignant and 8 - benignant. Thus, 66.6% of all tumors accounted for malignant neoplasms, and 33.3% - benignant.

At the outpatient examination of dogs preferential localization of tumors was determined. According to our data neoplasms affect the oral cavity (62.5), then mouth (29.2%) and eyes (8.3%).

As for the age the dogs aged 9 to 12 years suffer from melanoma melanocytomamost often. The average age of the dogs suffering from spontaneous tumors is approximately 9.4 years.

The percentage of males affected by melanoma and melanocytoma was 70.8% and the proportion of females 29.2%, respectively.

Golden retrievers and half-breed dogs are susceptible to melanoma and melanocytoma most of all breeds of dogs.

### REFERENCES

- 1. MacEwen, E. G., Adjuvant therapy for melanoma in dogs: results of randomized clinical trials using surgery, liposome-encapsulated muramyl tripeptide, and granulocyte macrophage colony-stimulating factor, *Clinical Cancer Research*, 1999; **5**(12): 4249-4258.
- Barker, B. F., Oral muscosal melanomas: The WESTOP Banff workshop proceedings. Oral Surgery, Oral Medicine, Oral Pathology, *Oral* Radiology, and Endodontology, 1997; 83(6): 672-679.
- Ramos-Vara, J. A., Retrospective study of 338 canine oral melanomas with clinical, histologic, and immunohistochemical review of 129 cases, Veterinary Pathology Online, 2000; 37(6): 597-608
- 4. Rapidis, A. D., Primary malignant melanoma of the oral mucosa, *Journal of oral and maxillofacial surgery*, 2003; **61**(10): 1132-1139.
- Eisen, D. & Voorhees, J. J., Oral melanoma and other pigmented lesions of the oral cavity, Journal of the American Academy of Dermatology, 1991; 24(4): 527-537.
- Umeda, M., Premalignant melanocytic dysplasia and malignant melanoma of the oral mucosa, *Oral oncology*, 2002; 38(7): 714-722.
- 7. Pour, H., Malignant melanoma of the oral cavity: a review of literature, *Indian Journal of Dental Research*, 2008; **19**(1): 47.

- Tanaka, N., Clinical investigation of amelanotic malignant melanoma in the oral region, *Journal* of oral and maxillofacial surgery, 2004; 62(8): 933-937.
- 9. Patrick, R. J., Fenske, N. A.& Messina, J. L., Primary mucosal melanoma, *Journal of the American Academy of Dermatology*, 2007; **56**(5): 828-834.
- Ebenezer, J.m Malignant melanoma of the oral cavity, *Indian Journal of Dental Research*, 2006; 17(2): 94.
- 11. Sanchez, J., Immunohistochemical characterization and evaluation of prognostic factors in canine oral melanomas with osteocartilaginous differentiation, *Veterinary Pathology Online*, 2007; **44**(5): 676-682.
- 12. Vinores, S. A., Blood-ocular barrier breakdown in eyes with ocular melanoma. A potential role for vascular endothelial growth factor/vascular permeability factor, *The American journal of pathology*, 1995; **147**(5): 1289.
- Singh, A. D., Bergman, L. & Seregard, S., Uveal melanoma: epidemiologic aspects, Ophthalmology Clinics of North America, 2005; 18(1): 75-84.
- 14. Withrow, S. J. & David, M. V., "Small animal clinical oncology" fourth edition, Saunders, an

- imprint of Elsevier Inc, 2007.
- Mitin, V.N.&Kozlovsky, N.G., Melanomas oral mucosa.Collection of abstracts of the first national conference on oncology small pets. M.: Publishing Group RCRC, 2005.
- 16. Folkman, J., Cole, P.& Zimmerman, S., Tumor behavior in isolated perfused organs: in vitro growth and metastases of biopsy material in rabbit thyroid and canine intestinal segment, *Annals of surgery*, 1966; **164**(3): 491.
- Williams, L. E.& Packer, R. A., Association between lymph node size and metastasis in dogs with oral malignant melanoma: 100 cases (1987-2001), Journal of the American Veterinary Medical Association, 2003; 222(9): 1234-1236.
- 18. Dewhirst, M. W., Local control and distant metastases in primary canine malignant melanomas treated with hyperthermia and/or radiotherapy, *International journal of hyperthermia*, 1985; **1**(3): 219-234.
- 19. Hyman, J. A., Koch, S. A.& Wilcock, B. P., Canine choroidal melanoma with metastases, *Veterinary ophthalmology*, 2002; **5**(2): 113-117.
- 20. Minami, T. & Patnaik, A. K., Malignant anterior uveal melanoma with diffuse metastasis in a dog, *Journal of the American Veterinary Medical Association*, 1992; **201**(12): 1894-1896.